



PATIENT

Teddy Wagner

PRESENTING CLINICAL SIGNS

History: Possible seizure vs hypoxia vs hypoglycemia

SPECIES

Canine

BREED

Yorkshire Terrier

SEX

Male Neutered

AGE

5 years

WEIGHT

20.8 lbs

INTERPRETED BY

Maggie Machen Lamy,
DVM, DACVIM
(Cardiology)

HOLTER MONITOR FINDINGS AND RHYTHM ASSESSMENT

Time analyzed	23:53h
Mean heart rate	80bpm
Maximum heart rate	216bpm
Minimum heart rate	42bpm
VPCs	0
APCs	66 singles

Interpretation: Underlying normal sinus rhythm with appropriate rate variation (limited diary available). Rare single APCs noted. Occasional sinus pauses while sleeping with a single ventricular escape beat (a normal response to bradycardia).

Rhythm diagnosis: Sinus rhythm with rare APCs.

RECOMMENDATIONS

Overall normal recording, with rare single APCs. These are considered normal in senior dogs, and unlikely to cause clinical signs. While presumably sleeping, the patient does have evidence of high vagal tone and sinus pauses which is typically a normal finding. No additional issues are noted.

The cause of the episodes remains unknown as what is seen here is unlikely to cause issues. That being said, an episode did not occur with the monitor in place. Full systemic evaluation is suggested in a senior pet, with an echocardiogram if a heart murmur is present.

No treatment is indicated based upon what is seen here. Reassess based upon clinical progression.

IMAGING PERFORMED BY

IMAGES

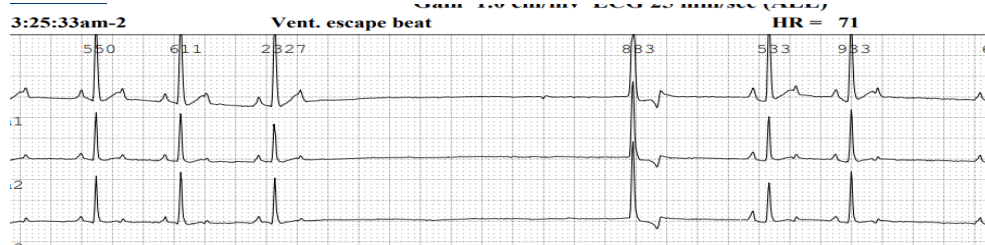

HOSPITAL NAME

Rockaway Animal Hospital

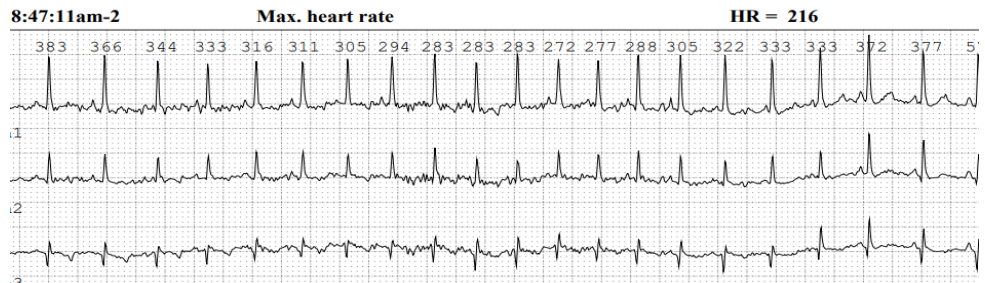

REFERRING VET

Dr. Maniar

INVOICE

30182

DATE

4/11/23

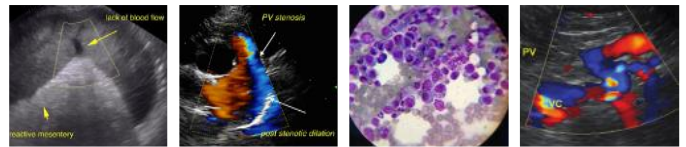

PATIENT

Teddy Wagner

The information and recommendations provided are based on the images presented by the referring veterinarian. No evaluation can be communicated regarding pathology that was not visible in the image/video clips provided.

SPECIES

Canine

Thank you for this referral. If the clinical or image interpretation does not parallel your findings or if I can be of any further assistance, please contact me.

BREED

Yorkshire Terrier

Maggie Machen Lamy, DVM
Diplomate of the American College of Veterinary Internal Medicine (Cardiology)
info@sonopath.com

SEX

Male Neutered

AGE

5 years

WEIGHT

20.8 lbs

INTERPRETED BY

Maggie Machen Lamy,
DVM, DACVIM
(Cardiology)

**IMAGING
PERFORMED BY**

HOSPITAL NAME

Rockaway Animal
Hospital

REFERRING VET

Dr. Maniar

INVOICE

30182

DATE

4/11/23